SHORT COMMUNICATIONS

DOI: 10.7589/2017-08-208

Prevalence of Urogenital Carcinoma in Stranded California Sea Lions (*Zalophus Californianus*) from 2005–2015

Alissa C. Deming,^{1,2,5} Kathleen M. Colegrove,³ Padraig J. Duignan,² Ailsa J. Hall,⁴ James F. X. Wellehan,¹ and Frances M. D. Gulland² ¹University of Florida, College of Veterinary Medicine, Department of Comparative, Diagnostic, and Population Medicine, 2015 SW 16th Avenue, Gainesville, Florida 32608, USA; ²The Marine Mammal Center, 2000 Bunker Road, Sausalito, California 94965, USA; ³Zoological Pathology Program, College of Veterinary Medicine, University of Illinois at Urbana–Champaign, 3300 Golf Road Brookfield, Illinois 60513, USA; ⁴Sea Mammal Research Unit, Scottish Oceans Institute, University of St. Andrews, St. Andrews, UK; ⁵Corresponding author: (email: ademing@ufl.edu)

ABSTRACT: Urogenital carcinoma is common in wild California sea lions (Zalophus californianus) along the west coast of the US. From 1979 to 1994, this cancer was observed in 18% (66/370) of necropsied subadult and adult sea lions at The Marine Mammal Center in Sausalito, California. A retrospective review of records from 1 January 2005 to 31 December 2015 was performed to characterize prevalence and characteristics of cancer over this decade. Fourteen percent (263/ 1917) of necropsied sea lions had cancer, of which 90% (237/263) were urogenital carcinoma. The prevalence of urogenital carcinoma was significantly higher in adults compared to juveniles and subadults. Advanced-stage disease with metastases was identified histologically in 78% (182/232) of cases and was the cause of death in 95% (172/ 182) of these cases. Metastases were most common in lung and lymph nodes, and hydronephrosis, secondary to ureter obstruction by metastases, was identified in 62% (114/185) of animals with advanced disease. No significant temporal change in prevalence was detected over the decade, and this highly aggressive, fatal cancer remains common in stranded California sea lions.

Key words: California sea lions, cancer, stranding, urogenital carcinoma, Zalophus californianus.

Cancer is rare in free-ranging marine mammals with the exception of two populations: beluga whales (*Delphinapterus leucas*) in the St. Lawrence River and California sea lions (*Zalophus californianus*) on the west coast of the US. Urogenital carcinomas (UGC) comprise the majority of cancers documented in California sea lions (Gulland et al. 1996) whereas a variety of cancers (papillomas, carcinomas, and adenocarcinomas) have been identified in belugas that have high levels of contaminants in their blubber (De Guise et al. 1995). In recent years, the annual prevalence of cancer reported in necropsied belugas from this population has declined (Lair et al. 2016); however, the current trend in prevalence of UGC in California sea lions is unknown. Environmental contaminants are also common in California sea lions, with cancer being eight- and sixtimes more likely in California sea lions with higher blubber levels of polychlorinated biphenyl (PCB) and dichloro-diphenyl trichloroethane (DDT), respectively (Randhawa et al. 2015). Thus, contaminant exposure may play a role in initiation or promotion of UGC, which likely has a multifactorial etiology. Other cofactors associated with California sea lion carcinogenesis include otarine herpesvirus 1 (OtHV1) and genetics (King et al. 2002; Bowen et al. 2005; Browning et al. 2014). Urogenital carcinoma is most frequent in adults, and sexual transmission of OtHV1 has been suggested (Buckles et al. 2007). There is no evidence for direct transmission of a clonal cancer (Leathlobhair et al. 2017).

From 1979 to 1994, metastatic carcinoma was diagnosed at postmortem examination in 18% (66/370) of wild subadult and adult California sea lions (Gulland et al. 1996). Urogenital carcinoma originates in the genital epithelium, and local invasion and widespread metastasis are common (Lipscomb et al. 2000). From 1991 to 2000, 15% (88/568) of adult California sea lions, most of which were younger adults, at The Marine Mammal Center (TMMC) were diagnosed with UGC (Greig et al. 2005). Cancer continues to be observed in stranded California sea lions, but the current prevalence of cancer has not recently been evaluated. Our objective was to

Age class	Sex	No. of sea lions necropsied	No. of sea lions with carcinoma	Prevalence (%)
Adult	Females	821	174	21.2
	Males	111	37	33.3
	Total	932	211	22.6
Juvenile–subadult	Females	182	5	2.7
-	Males	803	21	2.6
	Total	985	26	2.6
Total	Females	1003	179	17.8
	Males	914	58	6.3
	All	1917	237	12.4

TABLE 1. Prevalence of urogenital carcinoma in California sea lions (*Zalophus californianus*) of different age and sex classes necropsied at The Marine Mammal Center, Sausalito, California, from 2005–2015. Juvenile and subadult age classes were pooled because juvenile and subadult females cannot be easily distinguished and considered separately from adults.

assess the occurrence of UGC in California sea lions from 2005 to 2015 and to determine if temporal changes in prevalence have occurred.

The Marine Mammal Center is a rehabilitation facility that examines stranded marine mammals from 1,125 km of California coastline (Grieg et al. 2005). Necropsy records were reviewed from juvenile, subadult, and adult California sea lions examined at TMMC from January 1, 2005 to December 31, 2015. Records included gross findings, sex, weight, standard length, nutritional status (score 1-5), evidence of pregnancy (lactation, placental scarring, fetus), stage of sagittal crest development, and tooth development and wear. Standard length, tooth wear, and sagittal crest development were used to determine age class as defined in Grieg et al. (2005): pup (0-1 yr), yearling (1–2 yr), juvenile male (2–4 yr), subadult male (4-8 yr), juvenile or subadult female (2-5 yr), adult female (5+ yr), and adult male (8+ yr). Juvenile and subadult age classes were pooled and considered separately from adults in some data analyses, as the prevalence of cancer is known to be significantly higher in sexually mature animals (Grieg et al. 2005). Samples from all major organs were examined histologically from all fresh dead or euthanized animals. Any patient with a diagnosis of cancer was included in this study. Cases histologically characterized as carcinoma in situ or as locally invasive carcinoma with no metastasis (Colegrove et al. 2009) were defined as early stage disease. Advanced-stage disease was defined by gross and histologic evidence of metastasis. Prevalences were compared using chi-squared analysis, and a beta regression model was used to examine differences in proportions using the R package (R Development Core Team 2016).

Necropsies were performed on 985 juvenile and subadult and 932 adult California sea lions. There were 1,003 females and 914 males (Table 1). Fourteen percent (263/1917) of all California sea lions necropsied had cancers (Table 1), of which 90% (237/263) were grossly or histologically identified as UGC, while 10% (26/263) were other cancers including uterine leiomyomas, lymphomas, and adrenal cortical carcinomas (Table 2).

Of the juveniles and subadults, 2.6% (26/ 985) had UGC whereas adults had a significantly higher prevalence of 23% (211/932; P < 0.001). In juveniles and subadults, metastasis was documented in 77% (20/26) of cases, and UGC was the cause of death in all but one of these animals. There were 13 to 30 (mean 19) cases of UGC in adult California sea lions each year (Fig. 1). Annual prevalence varied among years (range 11–51%), but when year was included in the model to test for a trend in the proportions (i.e., a decline or increase over time), there was no statistically significant TABLE 2. Nonurogenital carcinoma cancer cases in California sea lions (*Zalophus californianus*) that were necropsied and evaluated histologically at The Marine Mammal Center, Sausalito, California, from 2005–2015. Age, sex, tumor type, location, and metastasis are listed for each case. The presence of urogenital carcinoma is also noted, as several animals had both urogenital carcinoma and an unrelated cancer concurrently. (A=adult, J=juvenile, F=female, M=male).

Age class	Sex	Type of primary tumor and location	Metastasis location	Concurrent urogenital carcinoma
A	F	Adenoma, adrenal cortex	None	Cervix, carcinoma in situ
А	F	Adenoma, adrenal cortex	None	Cervix, carcinoma in situ
А	F	Carcinoma, adrenal cortex	Lymph node ^a	Vagina and cervix, carcinoma in situ
А	F	Leiomyoma- cervix	None	Vagina and cervix, carcinoma in situ
А	F	Leiomyoma, uterus; Papilloma, tongue	None	Vagina and cervix, carcinoma in situ
А	F	Leiomyoma, uterus	None	No
Α	F	Leiomyoma, uterus	Oropharynx	Vagina and cervix, invasive carcinoma
А	F	Leiomyoma, uterus	None	No
Α	F	Leiomyoma, uterus	None	No
А	F	Leiomyosarcoma, uterus	None	No
А	F	Lymphoma, esophagus	None	No
А	F	Lymphoma, multiple LNs	Multiple lymph nodes	No
А	F	Lymphoma, T-cell	Duodenum, ileum, liver, lymph nodes	Vagina and cervix, invasive carcinoma
А	F	Papillary adenocarcinoma, ovary	Uterus and ovary ^a	Vagina and cervix, invasive carcinoma
А	F	Papillary adenoma, ovary	None	No
A	F	Adenoma, pancreas	None	No
А	F	Poorly differentiated sarcoma, eye; hibernoma, free abdominal mass	None	No
А	F	Poorly differentiated sarcoma, eye	Lungs	No
А	F	Hemangioma, uterus	None	Vagina and cervix, invasive carcinoma
А	F	Spindle cell sarcoma, abdominal mass	Unknown (patient released)	Unknown (patient released)
А	F	Squamous cell carcinoma, tonsil	Lymph nodes, lung, liver	No
А	F	Lipoma, vagina	None	No
A	М	Seminoma, testicle	None	No
J	М	Hemangioma, liver	None	No
J	М	Lymphoma, thoracic masses and gastric mass	Lungs, heart	No

^a Metastasis associate with urogenital carcinoma

change in prevalence over time (type II chisquared test P=0.560).

Histology was performed on 232 of the 237 UGC cases identified on gross necropsy. Of these cases, 22% (50/232) were early stage and 78% (182/232) were advanced stage (Table 3). Carcinoma in situ of the cervix, vagina, penis, or prepuce with no evidence of metastasis was diagnosed in 19% (45/232) of UGC cases and locally invasive carcinoma with no evidence of metastasis in 2% (5/232). All early stage cases were considered incidental findings, and the primary cause of stranding was most-often associated with domoic acid intoxication, trauma, leptospirosis, or pneumonia. Carcinoma in situ of the cervix, vagina, penis, or prepuce with metastasis was diagnosed in 17% (39/232) of UGC cases; metastases, but no

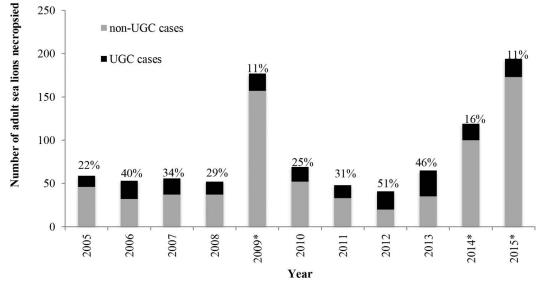

FIGURE 1. Total number of California sea lions (*Zalophus californianus*) necropsied (grey and black combined) and diagnosed histologically with urogenital carcinoma (black) and without urogenital carcinoma (grey) at The Marine Mammal Center, by year, from 2005 to 2015. Each year's prevalence is indicated by percentage above bar. *=2009 was an El Niño year.

primary lesion, were seen in 12% (27/232) of UGC cases, and invasive carcinoma in the cervix or vagina or in the penis or prepuce with metastases was present in 50% (116/232) of UGC cases. Metastatic disease was considered the primary cause of death in 95% (172/ 182) of California sea lions with advancedstage UGC.

Metastatic lesions were identified in a number of organs (Table 4), especially the sublumbar lymph node. Nodal enlargement secondary to metastases frequently resulted in obstruction of ureters with sequela of hydroureter and hydronephrosis. Hydronephrosis was present in 62% (114/185; male=19/42, female=95/143) of advanced-stage cases. Clinical signs in advanced-stage cases included hind limb swelling, paresis, or paralysis (49%, 90/185; male=21/42, female=69/143) and genital swelling or penile or vaginal prolapse (62%; 114/185; males=29/42, female=85/143). None of these findings was present in early

TABLE 3. Number (n) and prevalence (%) of various stages of urogenital carcinoma diagnosed histologically in juvenile, subadult, and adult California sea lions (*Zalophus californianus*, n=232) necropsied at The Marine Mammal Center, Sausalito, California, from 2005–2015. Early stage cases had no evidence of metastasis and included carcinoma in situ and locally invasive carcinoma; advanced-stage cases had metastatic lesions. Females and males are considered separately, as well as together, to show prevalence of each stage of urogenital carcinoma in all cases and between sexes.

Stage of urogenital		No. of urogenital carcinoma cases $(\%)$		
carcinoma	Histologic description	Females	Males	All
Early stage	Carcinoma in situ	29/175 (17)	16/57 (28)	45/232 (19)
	Locally invasive carcinoma	5/175 (3)	0/57 (0)	5/232 (2)
Advanced stage	Carcinoma in situ with metastases	27/175 (15)	12/57 (21)	39/232 (17)
Ũ	Invasive carcinoma with metastases	100/175 (57)	16/57 (28)	116/232 (50)
	No primary identified but metastases present	14/175 (8)	13/57 (23)	27/232 (12)

TABLE 4. Distribution of metastases detected via histologic evaluation of California sea lions (*Zalophus californianus*) with advanced urogenital carcinoma (n=182).

Location of metastatic lesion	No. (%) of animals		
Lymph node	171 (94)		
Lung	127 (70)		
Liver	87 (48)		
Uterus	78 (55)		
Ovary	66 (37)		
Kidney	66 (36)		
Urinary bladder	52 (29)		
Adrenal gland	47 (26)		
Mesentery	33 (18)		
Diaphragm	26 (14)		
Spleen	22 (12)		
Urethra/ureter	11 (6)		
Skeletal muscle	11 (6)		
Small intestine	11 (6)		
Aorta	8 (4)		
Pericardium	6 (3)		
Prostate	5 (12)		
Vertebrae	5 (3)		
Large intestine	5 (3)		
Pancreas	4 (2)		
Heart	4 (2)		
Brain	4 (2)		
Mediastinum	4 (2)		
Renal capsule	2(1)		
Testicle	3 (8)		
Tonsils	3 (2)		
Pituitary	1 (1)		

stage cases. State of nutrition (SON) was significantly lower (two-tailed *t*-test, P=0.008) in animals with advanced-stage disease (SON mean=1.98, standard deviation [SD]=0.68, n=182) compared to animals diagnosed with early stage disease (SON mean=2.34, SD=0.72, n=50).

A high prevalence of cancer in stranded California sea lions was confirmed, with 263 cancer cases observed over a decade and urogenital carcinoma accounting for 90% of cases. The number of UGC cases observed from 2005 to 2015 were more than triple the number described for this species between 1979 and 1994 (Gulland et al. 1996) and more than twice the number observed from 1990 to 2001 (Greig et al. 2005). Although the prevalence in necropsied animals was highly variable among years, with no significant temporal trend, the increase in numbers of cases is likely a reflection of the increasing CSL population, which has expanded from approximately 161,000 in the mid-90s to over 296,000 (Carretta et al. 2015).

Most cancers occurred in adult CSL in our study, with few cases in juveniles, a distribution common in humans and animals (Howlader et al. 2017). The prevalence of carcinoma was highest in adult males, which is of interest because they also have the highest levels of organochlorine contaminants (Randhawa et al. 2015) and a higher prevalence of OtHV1 infection (Buckles et al. 2007). We did not diagnose UGC in yearlings or pups; however, there are rare reports of UGC in yearling California sea lions (Greig et al 2005). The virus associated with UGC, OtHV1, has been identified in CSL pups (Buckles et al. 2007), although no known cases of UGC have been documented in this age class.

In wild California sea lions, diagnosis of UGC in live animals is difficult. The number of cases with advanced-stage metastatic disease, but with no observed primary genital lesion, identified the risk of false-negative genital biopsies when testing live animals for carcinoma. Unbiased sampling of free-ranging California sea lions is challenging, making its true prevalence hard to establish. There is an inherent sampling bias associated with assessing prevalence of any disease in a stranded group of animals, as the results of sampling those animals reflects the factors influencing their stranding. Reasons other than cancer, such as changes in prey distribution, toxic algal blooms, and disease outbreaks, can increase strandings, altering the prevalence of cancer in the sample (Greig et al. 2005). However, the long-term data (1997 to present) collected on sea lions at TMMC minimized the effect of short-term influences on the mortality patterns that we observed.

The high number of animals that we diagnosed with this aggressive cancer demonstrated that UGC continues to be common in wild California sea lions. Thus, UGC in sea lions can serve as a spontaneous disease model to help elucidate the complex cellular derangements that accrue in cellular transformation, malignancy, and metastasis (Browning et al. 2015).

This study was permitted by the National Marine Fisheries Service Marine Mammal Protection Act permit number 18786 and the Institutional Animal Care and Use Committees of the University of Florida (no. 201608188) and the Marine Mammal Center (2014-1). The study was funded by the Geoffrey Hughes Research Fellowship. We thank the dedicated staff and volunteers at The Marine Mammal Center for the care provided to all animals. Particular thanks to Barbie Halaska, Christine Fontaine, Tenaya Norris, Lauren Rust, Erin Brodie, and Liz Wheeler for assisting with necropsies and tissue sampling.

LITERATURE CITED

- Bowen L, Aldridge BM, Delong R, Melin S, Buckles EL, Gulland F, Lowenstine LJ, Stott JL, Johnson ML. 2005. An immunogenetic basis for the high prevalence of urogenital cancer in a free-ranging population of California sea lions (*Zalophus californianus*). *Immunogenetics* 56:846–848.
- Browning HM, Acevedo-Whitehouse K, Gulland FMD, Hall AJ, Finlayson J, Dagleish MP, Billington KJ, Colegrove K, Hammond JA. 2014. Evidence for a genetic basis of urogenital carcinoma in the wild California sea lion. *Proc R Soc London Ser B* 281: e20140240.
- Browning HM, Gulland FMD, Hammond JA, Colegrove KM, Hall AJ. 2015. Common cancer in a wild animal: The California sea lion (*Zalophus californianus*) as an emerging model for carcinogenesis. *Philos Trans R Soc London Ser B* 370:e20140228.
- Buckles EL, Lowenstine LJ, DeLong RL, Melin SR, Vittore RK, Wong HN, Ross GL, St Leger JA, Greig DJ, Duerr RS, et al. 2007. Age-prevalence of Otarine Herpesvirus-1, a tumor-associated virus, and possibility of its sexual transmission in California sea lions. *Vet Microbiol* 120:1–8.
- Carretta JV, Oleson EM, Baker J, Weller DW, Lang AR, Forney KA, Baker J, Muto MM, Hanson B, Orr AJ, et al. 2015. U.S. Pacific marine mammal stock assessments 2014. NOAA Southwest Fisheries Science Center Technical Memorandum NOAA-TM-NMFS-SWFSC-549. US Department of Commerce, 1 pp.
- Colegrove KM, Gulland FM, Naydan DK, Lowenstine LJ. 2009. Tumor morphology and immunohistochemical expression of estrogen receptor, progesterone recep-

tor, p53, and Ki67 in urogenital carcinoma of California sea lions (Zalophus californianus). Vet Pathol 46:642–655.

- De Guise S, Martineau D, Béland P, Fournier M. 1995. Possible mechanisms of action of environmental contaminants on St. Lawrence beluga whales (*Del-phinapterus leucas*). Environ Health Persp 103 (Suppl 4):73–77.
- Greig, DJ, Gulland FMD, Kreuder C. 2005. A decade of live California sea lion (Zalophus californianus) strandings along the central California coast: Causes and trends, 1991–2000. Aquat Mamm 31:11–22.
- Gulland FM, Trupkiewicz JG, Spraker TR, Lowenstine LJ. 1996. Metastatic carcinoma of probable transitional cell origin in 66 free-living California sea lions (*Zalophus californianus*), 1979 to 1994. J Wildl Dis 32:250–258.
- Howlader N, Noone AM, Krapcho M, Miller D, Bishop K, Kosary CL, Yu M, Ruhl J, Tatalovich Z, Mariotto A, et al. 2017. SEER Cancer Statistics Review, 1975– 2014. National Cancer Institute, Bethesda, MD. https://seer.cancer.gov/csr/1975_2014/. Accessed April 2017.
- King DP, Hure MC, Goldstein T, Aldridge BM, Gulland FMD, Saliki JT, Buckles EL, Lowenstine LJ, Stott JL. 2002. Otarine herpesvirus-1: A novel gammaherpesvirus associated with urogenital carcinoma in California sea lions (Zalophus californianus). Vet Microbiol 86:131–137.
- Lair S, Measures LN, Martineau D. 2016. Pathologic finding and trends in mortality in the beluga (*Delphinapterus leucas*) population of the St. Lawrence Estuary, Quebec, Canada, from 1983 to 2012. *Vet Pathol* 53:22–36.
- Leathlobhair MN, Gulland FMD, Murchison EP. 2017. No evidence for clonal transmission of urogenital carcinoma in California sea lions (Zalophus californianus). Wellcome Open Res 2:46.
- Lipscomb TP, Scott DP, Garber RL, Krafft AE, Tsai MM, Lichy JH, Taubenberger JK, Schulman FY, Gulland FMD. 2000. Common metastatic carcinoma of California sea lions (*Zalophus californianus*): Evidence of genital origin and association with novel gammaherpesvirus. *Vet Pathol* 37:609–617.
- R Development Core Team. 2016. R: A language and environment for statistical computing. R Foundation for Statistical Computing, Vienna, Austria. http:// www.R-project.org. Accessed Month XXXX.
- Randhawa N, Gulland F, Ylitalo GM, DeLong R, Mazet JAK. 2015. Sentinel California sea lions provide insight into legacy organochlorine exposure trends and their association with cancer and infectious disease. One Health 1:37–43.

Submitted for publication 27 August 2017. Accepted 22 December 2017.